

# Giant cell [temporal] arteritis



By Dr Boon Ham, Ophthalmologist

**G**iant cell arteritis (GCA) is a systemic vasculitis of unknown aetiology affecting medium and large arteries. New-onset headache in any patient over 50 years prompts consideration of GCA, as early recognition and treatment is critical to prevent blindness. Superficial temporal artery biopsy is most helpful for diagnosis (but false negatives occur).

## Epidemiology

Primarily affects Caucasians, especially northern European. Gene for HLA-DRB1-04 has been identified as a risk factor. Female:male ratio is 4-6 : 1. Rare before the age of 50.

## Pathophysiology

Cause unknown. Characterised by granulomatous inflammation, mostly along the internal elastic lamina of arterial walls. Inflammation may be followed by intimal proliferation and eventual stenosis or occlusion of the arterial segment. It is a T-cell dependent and antigen driven process, perhaps involving infectious agents (?HSV).

## Clinical presentation

- Headache is most universal (85% cases), usually unilateral and over the temporal or occipital area, often worse at night, and gradually worsens over several days.
- Visual loss varies: sudden painless loss or transient initially (but blindness eventuates in 20-50% of those untreated). Bilateral visual loss within 2-3 weeks in >50% of untreated patients.
- Jaw/tongue claudication
- Diplopia
- Constitutional symptoms: anorexia and weight loss; fever and night sweats; malaise; and depression.

Diagnostic criteria (3 of the following)

- Age over 50 years
- New onset of headache or localised head pain
- Temporal artery tenderness or decreased temporal arterial pulse
- Westergren ESR >50 mm/h
- Arterial biopsy positive

## Ophthalmic findings

Arteritic ischaemic optic neuropathy (AION) with eventual optic atrophy is the most common cause of visual loss (15% of patients). A relative afferent pupillary defect is present with monocular AION. The disc is oedematous and pale. Commonly, flame haemorrhages are located adjacent to the disc and the peripapillary retinal arterioles are often narrowed (Fig. 1)

Other ophthalmic manifestations include: branch retinal vein occlusion; central retinal artery occlusion; choroidal infarction; anterior segment ischaemic, cotton wool spots; and cranial nerve palsies (3rd most common).

Systemic complications include CVA and increased risk of thoracic aortic aneurysm/dissection.



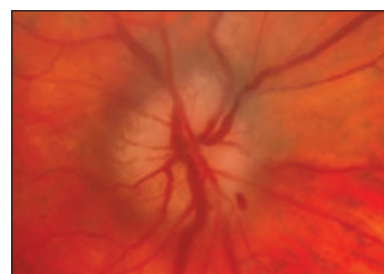

■ Fig 1. Pale disc; disc haemorrhage

## Investigations

Superficial temporal artery biopsy remains the criterion standard for diagnosis, and should be performed promptly, within two weeks of commencing steroids.

Raised ESR (but up to 10% may have ESR <30 or normal) and CRP together have the greatest predictive value – sensitivity 100% and specificity 97%.

IV Fundus Fluorescein Angiogram (FFA) checks for choroidal hypoperfusion.

## Management

Symptoms usually improve within days of steroid treatment. Arteritic ischaemic optic neuropathy is a medical emergency requiring IV methylprednisolone (1gm / day) for the first 3 days followed by high dose oral steroids (60-100 mg), tapered according to clinical response. The aim is to prevent visual loss, including the fellow eye. Some cases progress to visual loss despite therapy. ■

## EYE SURGERY FOUNDATION

- Perth's only freestanding Ophthalmic Day Hospital
- Improving ophthalmic research and technology for the Western Australian community for 16 yrs.
- Certification to ISO 9001 standard

### Expert day surgery for

- Cataract Extraction and Lens Implant • Pterygium
- Glaucoma • Oculoplastic Surgery • Strabismus • Corneal Transplant
- All types of Refractive Surgery – LASIK, LASEK, PRK, CTK, Phakic Lens and Refractive Lens Exchange (RLE)

#### Dr Ian Anderson

Tel: 6380 1855

#### Dr Steve Colley

Tel: 9385 6665

#### Dr Dru Daniels

Tel: 9381 3509

#### Dr Blasco D'Souza

Tel: 9258 5999

#### Dr Graham Furness

Tel: 9440 4033

#### Dr Annette Gebauer

Tel: 9389 6666

#### Dr David Greer

Tel: 9481 1916

#### Dr Boon Ham

Tel: 9474 1411

#### Dr Philip House

Tel: 9316 2156

#### Dr Chris Kennedy

Tel: 9382 9422

#### Dr Ross Littlewood

Tel: 9374 0620

#### Dr Nigel Morlet

Tel: 9385 6665

#### Dr Alan Nicoll

Tel: 9381 6311

#### Dr Rob Paul

Tel: 9339 8740

#### Dr Stuart Ross

Tel: 9250 7702

#### Dr Andrew Stewart

Tel: 9381 5955

#### Dr Anita Tandon

Tel: 9258 5999

*Our Vision is Improved Vision*

[www.eyesurgeryfoundation.com.au](http://www.eyesurgeryfoundation.com.au)

42 Ord Street West Perth WA 6005

**Contact:** Helen Smith Ph: 9481 6277 Fax: 9481 6278

Email: [info@eyesurgeryfoundation.com.au](mailto:info@eyesurgeryfoundation.com.au)